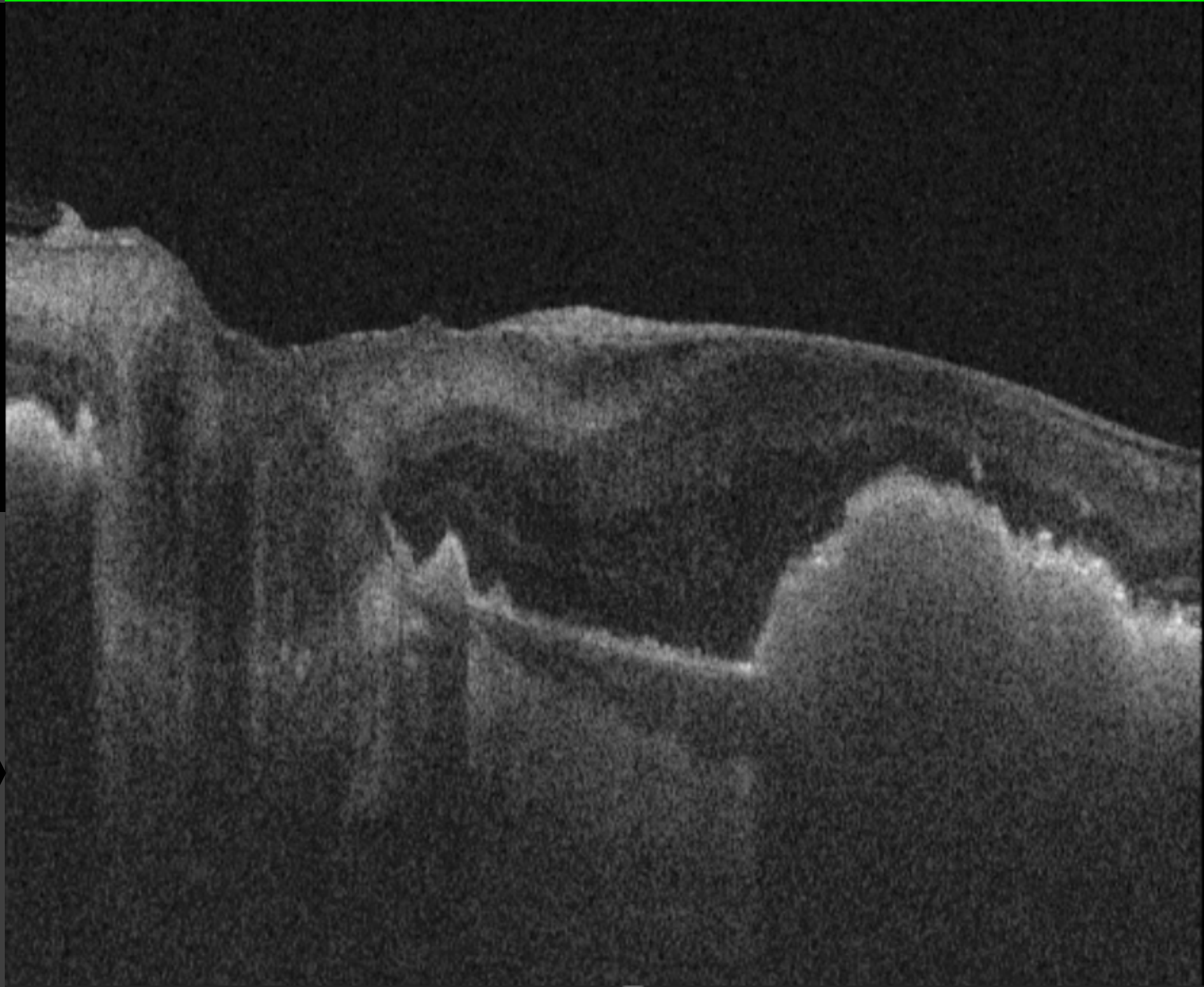
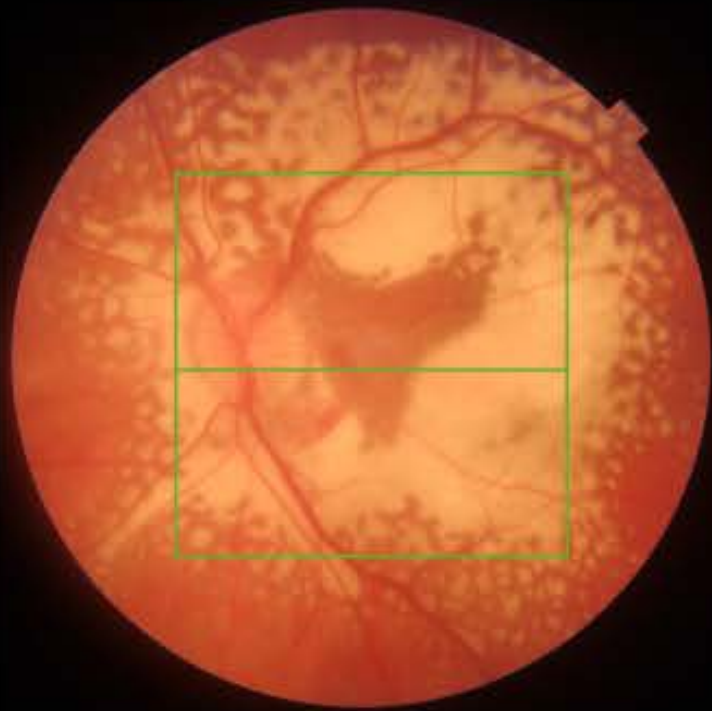




Optical Coherence Tomography
showing extensive subretinal
exudation (left eye).

Patient : 16 yr male,
left coats' disease.

VA : RE; 6/3.8

LE; counting fingers.